Ultrasound examination lengths survey analysis



Executive Summary

In February and March 2012, the Society and College of Radiographers (SCoR) surveyed sonographers in the UK about the length of ultrasound examinations. Nearly 450 respondents answered a range of questions in an online questionnaire. This document presents an analysis of this survey and the following bullet points highlight the main findings:

- Respondents were asked to consider a list of standard ultrasound examinations and say, for each, how long their unit allowed and what they considered the ideal examination length. In eight out the nineteen examinations, half or more of respondents have 'allowed' examination lengths less than the overall modal 'ideal' examination length.
- Respondents commented that actual examination lengths vary depending on the individual patient circumstances; planning can be affected by late additions of urgent patients; and that time pressure can exacerbate the issue of work-related musculo-skeletal disorders (WRMSDs) in sonographers.
- The majority of respondents (75%) say that no extra time is allowed in their unit for teaching. However, in units where extra time is allowed, they normally allow 10 minutes extra time for teaching per case. A large number of respondents commented that sonographers should be allowed additional time for teaching.
- 49% of respondents have seen no change to examination lengths in their units over the last two years; 30% have seen an increase in examination lengths; and 21% have seen a decrease. The main reasons for changes are pressure to increase the number of patients seen; changes in procedures; Fetal anomaly screening programme (FASP) guidelines; and in response to increasing WRMSDs in sonographers.
- When asked for their general comments, the main concerns raised by respondents centre around mounting expectations of ultrasound services, and a focus on targets, increasing the pressure / stress on staff and having a negative impact on service quality.

Contents

1. Introduction	2
2. Ultrasound examination lengths	
2.1 'Allowed' versus 'ideal' – modal analysis	
2.2 Percentage of departments with examination lengths shorter than the modal length	
2.3 Comments on examination lengths	
3. Teaching time per case	7
3.1 Extra time allowed	7
3.2 Comments on teaching time	7
4. Changes to examination lengths	8
4.1 Changes over the last two years	8
4.2 Reasons for changes	9
4.3 Comments on changes	9
5. General comments	10
Appendix A – Unit 'allowed' examination lengths	12
Appendix B – 'Ideal' examination lengths	13
Appendix C – Questionnaire (pdf only)	15

1. Introduction

This document presents an analysis of an online survey of the sonographer workforce in the UK by SCoR in February and March 2012. The purpose of the survey was to gather data on the length of standard ultrasound examinations.

We identified 1518 sonographers from SCoR membership and public voluntary register of sonographers' database and emailed to ask if they would complete the online questionnaire. The questionnaire was answered by 446 (29% response rate) which is considered a good response rate for online surveys. Not all respondents answered every question, so some questions have different response rates.

The profile of the respondents is as follows:

- 23% of respondents are lead sonographers or department managers.
- Responses were received from across the UK: England 86%; Northern Ireland 2%; Scotland 8%; Wales 5%.
- NHS is the main employer of 95% of the respondents.

2. Ultrasound examination lengths

2.1 'Allowed' versus 'ideal' – modal analysis

Respondents were asked how much time their unit allowed for each of the following standard ultrasound examinations. They were then also asked how long they consider the examination should take. The following graphs shows the answer times selected by the greatest number of respondents i.e. the modal responses. Full tables of the frequency of responses can be found in appendices A and B.

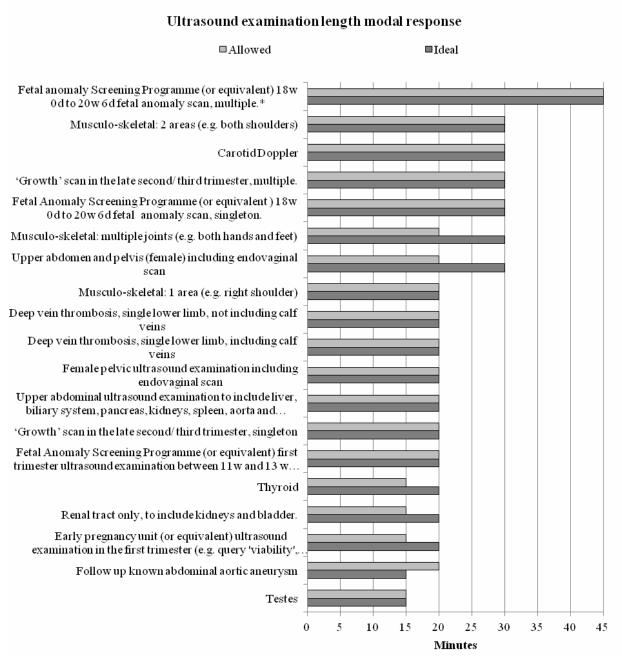

^{*}Note: The response to 'Fetal anomaly Screening Programme (or equivalent) 18w 0d to 20 w 6d fetal anomaly scan, multiple' cannot be accurately represented on this chart. The modal responses in relation to this examination were: How long does your unit allow? 45 minutes or more; and How long to you consider this examination should take? I hour or more.

The modal responses for ultrasound leads and departmental manager differ slightly to those of other respondents. Their 'ideal' examination lengths are similar to those of other respondents. However, their 'allowed' times are more likely to be the same as these 'ideal' times i.e. there is less of a difference between their 'allowed' and 'ideal' examination lengths.

2.2 Percentage of departments with examination lengths shorter than the modal length

The above analysis of modal examination lengths does not give the full story: as the full tables of response frequencies in appendices A and B show, there are significant numbers of respondents with examination lengths shorter than the mode. The following graph illustrates the percentage of respondents with examination lengths shorter than the modal 'allowed' lengths and the modal 'ideal' lengths.



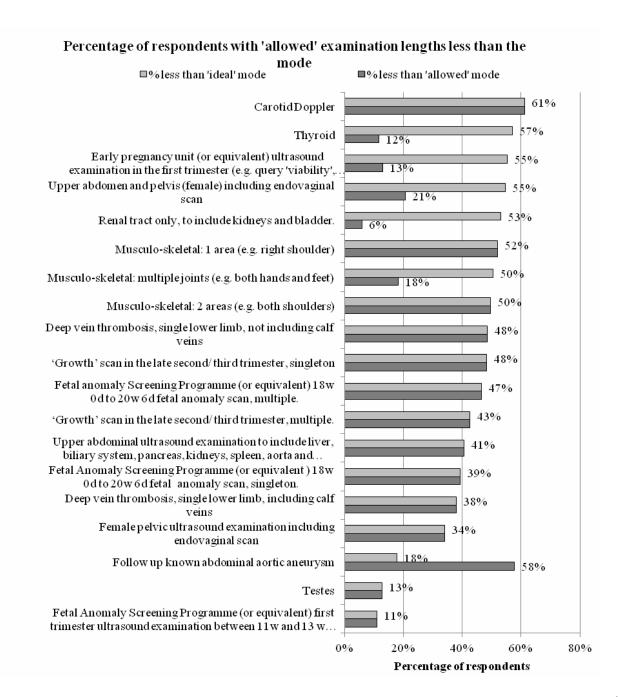

The above graph shows that in eight out the nineteen examination types 50% or more of respondents have 'allowed' examination lengths less than the modal 'ideal' examination length.

2.3 Comments on examination lengths

Respondents were asked if they had any comments about their responses on examination lengths. They were asked to include whether resources such as helpers are available that may affect examination times. The most frequent themes to emerge from these comments are given in the table below. The three most frequent factors highlighted are that actual examination lengths vary depending on the individual patient circumstances; planning can be affected by late additions of urgent patients; and that time pressure can exacerbate the issue of musculo-skeletal disorders in sonographers.

Theme	Number of	Illustrative comments
	respondents	
Examination	42	"Much depends on patient size, mobility and condition. If this could be
lengths depend		factored in more effectively then the job would be less stressful."
on individual		
patient		
circumstances		
Late additions	28	"Although bookings are made at these timings there are constantly 'urgent
to lists		scans' fitted in during the day- can add up to one third of patient numbers-
		so the timings of bookings are irrelevant- just ask us how many patients we
		scan in one day! 30- 40!"
Sonographer	16	"Given the responsibility of sonographers and the need to have made a
work-related		diagnostic conclusion (report) from the scan before the patient leaves the
musculo-		department, sonographers have little or no option but to carry on working.
skeletal		When chatting amongst my colleagues up and down the country, this is a
disorders		common theme; - and yet, here is a group of workers who must ensure they
		have breaks due to the risk of repetitive strain. This has been well
		established for many years and yet nothing seems to change and the upper
		echelons, including radiologists, who make decisions on staff who are
		scanning busy lists all day & every day, do not seem to hear. Within the
		space of 18 months I know of 6 colleagues who have had absence from
		work due to repetitive strain injury. Additionally I personally know of three
		sonographers who have had to have shoulder surgery and, of a further
		three sonographers who have had to leave the profession due to RSI. Given

Theme	Number of respondents	Illustrative comments
		that some Trusts are changing entitlements to sick pay, and, nationally
		looking at increasing the retirement age, where does this leave this
		dedicated but vulnerable group of health care professionals."
Examination	15	"I always feel rushed and pressurised to complete scans in the allotted
lengths are too		time. Time limits are set by departmental manager. Some more experienced
short		sonographers are more speedy at completing exams, but as a general
		sonographer expected to scan anything on any list, I do find I am more
		stressed when lists run behind. Management are not concerned whether we
		complete lists on time but how many scans are done on each list!"
Helpers not	14	"No help, no clinical support worker, no clerical support all typing etc.
available		done by oneself, no support with prep of room/supplies etc."
Helpers aid	12	"All scans except obstetrics are performed with a helper which helps
process		greatly in keeping to times. Obstetric scan times could be reduced slightly
		if a helper was present."
Reporting adds	11	"US examinations are difficult to allocate prescriptive time to. Patient
to time		preparation and after care vary so much as does length of time to report
		due to result."
Multiple	9	"Multiple are booked for an 18 week early anomaly scan in addition to the
pregnancies		routine anomaly scan but we do not always get double/triple appts."
Impact on	9	"Times quoted do not allow for the fact that emergencies and extras are
breaks		squeezed in between the allocated scans, therefore reducing the actual
		scanning time for each patient. Breaks are not given for staff, except lunch.
		But it is usually a struggle to get 15 - 20 mins for lunch! Feel very rushed,
		worried about making mistakes. Not enough time to give to the patient to
		make them feel cared for. No wonder they complain of feeling like cattle, or
		just a number!!"
No set	9	"in our hospital there is no time allowed i.e. the patients are appointed
appointment		to the clinic every 10-15 minutes but ultrasound takes as long as is
times		required for the examination and the only constraints are the varying
		number of patients that may have to be scanned."
Mixed lists help	8	"Generally appointments are about right as no appointments are less than
		15 minutes and lists are case mixed so if one case takes a little longer than
		anticipated this is evened up by a case taking less time."

3. Teaching time per case

3.1 Extra time allowed

The majority of repsondents (75%) say that no extra time is allowed for teaching. However, in units where extra time is allowed, they normally allow 10 minutes extra time for teaching per case. There is no statistically significant difference¹ in whether extra time is allowed for teaching between England and the other UK countries.



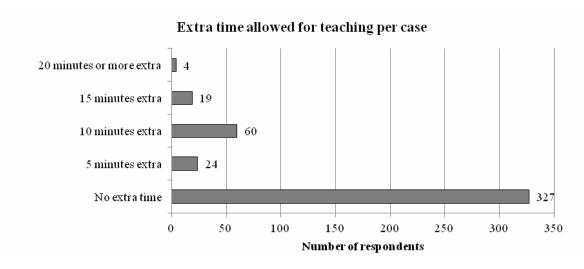

3.2 Comments on teaching time

Respondents were asked if they had any comments about their above responses on teaching time. The most frequent themes to emerge from these comments are given in the table below. By far the most frequent comment was that sonographers should be allowed additional time for teaching.

Theme	Number of	Illustrative comments
	respondents	
Should have	82	"We are a teaching hospital and almost every list is a teaching list. Not
additional time		having extra time is a real risk that is repeatedly highlighted but never
		addressed, despite several incidents of mistakes being made on scan when
		a student sonographer or doctor is scanning under supervision."
Work pressure	35	"It would be nice to be able to factor in enough time to go through this
impacts on		properly with the student / trainee especially when it is a complex case or
teaching		where you want to sit down and discuss the report and further research in
		more detail. This would probably add another 50% to examination time
		and would therefore have a detrimental effect on patient numbers and

¹ Chi-squared test (95% confidence) – Note for the purposes of this statistical analysis the responses from Northern Ireland, Scotland and Wales were combined to avoid low response numbers from individual countries adversely affecting the analysis.

Theme	Number of respondents	Illustrative comments
		consequently wait time."
Depends on	15	"I think at least 10 minutes extra would be acceptable when teaching
student		dependent upon whether student just started learning or nearly finished
experience		ultrasound course i.e. longer if only just started."
Use dedicated	13	"Training lists are booked separately. If it is not a dedicated list and there
teaching lists		is a student there is no extra time."
Process	11	"For student sonographers, no extra time is added. For trainee
different for		radiologists, a dedicated teaching list is arranged, and, on average, an
medical trainees		extra 20 mins is allocated per case. This is really needed for all trainees
		regardless of grade as it gives time to experiment with the technique, case
		discussion and practice report writing."
Impact on	9	"The members of staff not teaching have to work faster to compensate for
colleagues		the sonographer held up by teaching."

4. Changes to examination lengths

4.1 Changes over the last two years

49% of respondents have seen no change to examination lengths in their units over the last two years; 30% have seen an increase in examination lengths; and 21% have seen a decrease. There is a statistically significant difference² in the responses between England and the other UK countries, with respondents from England more likely to report that there has been a change in the past two years. Please note that the question did not look at any difference between changes in obstetric and non-obstetric examination lengths.



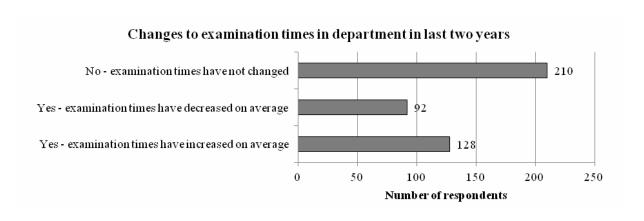

² Chi-squared test (95% confidence) – Note for the purposes of this statistical analysis the responses from Northern Ireland, Scotland and Wales were combined to avoid low response numbers from individual countries adversely affecting the analysis.

4.2 Reasons for changes

If examination lengths had changed in the last two years, respondents were asked to select the reason(s) from a given list which is illustrated in the graph below.



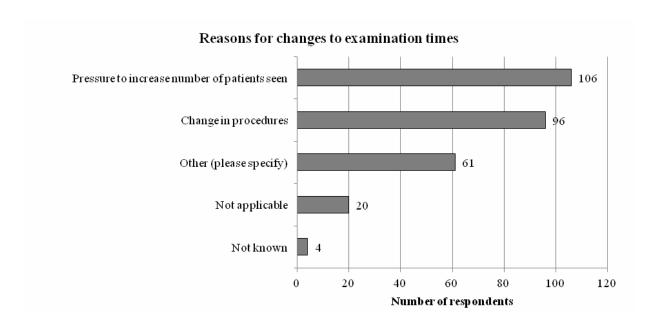

The main other free text responses were:

- due to national guidelines e.g. Fetal anomaly screening programme (FASP) guidelines and National screening committee guidelines (28 respondents); and
- in response to increasing work-related musculo-skeletal disorders in sonographers (11 respondents).

4.3 Comments on changes

Respondents were asked if they had any comments about changes in examinations length in the past two years. The most frequent themes to emerge from these comments are given in the table below. Many of the comments related to mid-trimester anomaly scan guidelines and a general increase in demand for ultrasound services.

Theme	Number of	Illustrative comments
	respondents	
Mid-trimester	24	"Only the anomaly scan appointments have increased from 20 mins to 30
anomaly scan		mins in line with the FASP guidelines."
Workload	23	"The total of ultrasound rooms has remained the same but the volume of
increases		work has tripled so time has to be decreased."
Protocol	12	"Our examination times have not changed but the way in which we work
changes		has. We now report all upper abdo case some of them do involve a

Theme	Number of respondents	Illustrative comments
		radiologist if cross sectional imaging is required. We have not been given any extra time to incorporate this into our daily work pattern and the next pt is awaiting their scan. It can be very stressful at times."
Nuchal Translucency (NT) Scan	11	"Only time that has changed is an extra 5mins for early scan plus NT 20min instead of 15min"

5. General comments

Finally, respondents were asked for any comments about ultrasound examination times either as they apply to your unit or in general terms. The word cloud gives a graphical display of the most frequently used words in the responses and the table below highlights the main themes which have not been already covered previously in this report.

The main concerns centre around mounting expectations of ultrasound services and a focus on targets increasing the pressure / stress on staff and having a negative impact on service quality.



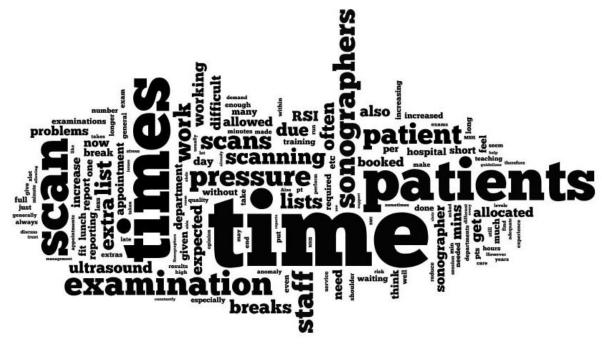

Word cloud credit: Wordle.net

Theme	Number of respondents	Illustrative comment
Impact on stress /	29	"Always feeling rushed and stressed, and as a manager I am expected
pressure / morale		to do all my admin duties in the middle of all my lists."
Increasing	27	"I have to say the hospital I am currently working in is very supportive
expectations		of its sonographers as a whole. However, in general and as technology
		improves the expectation of what can be detected on ultrasound scans is
		increasing and the quality of images is expected to be very high even
		when technically difficult due to body habitus or patient frailty or other
		factors. Appointment times have not changed to take account of these factors"
Impact on quality /	25	"We are constantly under pressure as still being asked to reduce
patients		times/exam further. The pressure is having a negative impact on the
		quality of service we are able to provide."
Pressure to meet	22	"Waiting list targets and efficiency drives are leading to heavily booked
targets		lists with no leeway for unforeseen problems leading to virtual conveyor
		belt scanning"
Staff shortages	18	"We are short staffed, struggling to get reliable agency staff. We have
		been out to advert several times!"
Impact on	15	"There is increasing pressure to speed up throughput. In my opinion we
communication		don't have time to listen to patients or explain things in detail because
with patients		of these demands."
Pressure from	14	"Our most recent manager has no ultrasound experience, only sees
management		statistics, not patients and staff."
Current	13	"They are quite generous times, with break am and pm, and not too
appointment		much pressure to fit in extras. It is allowable to say "no"."
lengths are fair		
Call for national	10	"I think it would be useful to have some guidance from a body such as
guidelines		The College of Radiographers on appointment times for general
		ultrasound as we have had in Obstetrics from FASP."

Appendix A – Unit 'allowed' examination lengths

Respondents were asked how long their ultrasound unit allowed for a number of standard examinations where applicable. The response frequencies are given in the table below.

				Time a	llowed	d (minu	ites)			
Answer Options	5	10	15	20	25	30	35	40	45 or more	Total response count
Early pregnancy unit (or equivalent) ultrasound examination in the first trimester (e.g. query 'viability', query ectopic)	4	41	147	142	0	12	0	0	1	347
Fetal Anomaly Screening Programme (or equivalent) first trimester ultrasound examination between 11w and 13 w 6d to include nuchal translucency measurement as part of the combined test.	0	4	34	218	28	59	0	2	2	347
Fetal Anomaly Screening Programme (or equivalent) 18w 0d to 20w 6d fetal anomaly scan, singleton.	0	0	8	103	36	220	0	4	2	373
Fetal anomaly Screening Programme (or equivalent) 18w 0d to 20w 6d fetal anomaly scan, multiple.	0	0	4	8	1	44	0	113	195	365
'Growth' scan in the late second/ third trimester, singleton	0	37	140	161	9	19	0	0	0	366
'Growth' scan in the late second/ third trimester, multiple.	0	8	43	94	8	144	2	42	18	359
Upper abdominal ultrasound examination to include liver, biliary system, pancreas, kidneys, spleen, aorta and retroperitoneum.	0	7	145	210	1	10	0	1	1	375
Renal tract only, to include kidneys and bladder.	0	22	173	168	0	3	1	0	0	367
Follow up known abdominal aortic aneurysm	2	59	137	140	0	5	0	0	0	343
Female pelvic ultrasound examination including endovaginal scan	0	12	122	229	4	26	0	0	0	393
Upper abdomen and pelvis (female) including endovaginal scan	0	3	71	117	5	95	1	64	2	358
Deep vein thrombosis, single lower limb, including calf veins	2	17	64	107	1	28	0	0	0	219
Deep vein thrombosis, single lower limb, not including calf veins	5	22	80	101	0	12	0	0	1	221
Testes	2	34	132	109	1	5	0	0	0	283
Thyroid	1	27	109	97	0	6	0	0	0	240
Carotid Doppler	0	11	43	76	1	79	0	4	0	214
Musculo-skeletal: 1 area (e.g. right shoulder)	1	13	61	62	1	6	0	0	0	144
Musculo-skeletal: 2 areas (e.g. both shoulders)	0	4	30	31	4	46	0	23	1	139
Musculo-skeletal: multiple joints (e.g. both hands and feet)	0	3	19	38	1	33	0	16	11	121

Appendix B - 'Ideal' examination lengths

Respondents were asked how long they considered a number of standard examinations should take. The response frequencies are given in the table below.

					7	Time (1	ninut	tes)					
Answer Options	5	10	15	20	25	30	35	40	45	50	55	1 hour or more	Total response count
Early pregnancy unit (or equivalent) ultrasound examination in the first trimester (e.g. query 'viability', query ectopic)	0	11	83	201	17	34	0	0	1	0	0	0	347
Fetal Anomaly Screening Programme (or equivalent) first trimester ultrasound examination between 11w and 13 w 6d to include nuchal translucency measurement as part of the combined test.	0	0	9	135	62	128	0	5	2	0	0	1	342
Fetal Anomaly Screening Programme (or equivalent) 18w 0d to 20w 6d fetal anomaly scan, singleton.	0	0	2	24	33	280	6	16	3	0	1	0	365
Fetal anomaly Screening Programme (or equivalent) 18w 0d to 20w 6d fetal anomaly scan, multiple.	0	0	0	0	1	21	4	57	100	60	12	106	361
'Growth' scan in the late second/ third trimester, singleton	0	16	115	198	9	21	1	0	0	0	0	1	361
'Growth' scan in the late second/ third trimester, multiple.	0	1	11	47	39	170	8	60	13	2	0	4	355
Upper abdominal ultrasound examination to include liver, biliary system, pancreas, kidneys, spleen, aorta and retroperitoneum.	0	5	39	237	35	39	0	3	1	0	0	1	360
Renal tract only, to include kidneys and bladder.	0	26	146	171	7	4	0	1	0	0	0	0	355
Follow up known abdominal aortic aneurysm	4	91	148	91	2	1	0	0	0	0	0	0	337
Female pelvic ultrasound examination including endovaginal scan	0	3	29	187	58	105	0	2	0	0	0	0	384
Upper abdomen and pelvis (female) including endovaginal scan	0	0	7	27	26	157	15	103	7	4	0	2	348
Deep vein thrombosis, single lower limb, including calf veins	0	2	40	107	11	52	1	2	0	0	0	0	215
Deep vein thrombosis, single lower limb, not including calf veins	1	23	87	89	2	12	0	1	1	0	0	1	217
Testes	1	27	122	111	2	4	0	0	0	0	0	0	267
Thyroid	1	17	98	102	4	3	0	0	0	0	0	0	225
Carotid Doppler	0	1	22	76	13	80	1	7	2	0	0	1	203
Musculo-skeletal: 1 area (e.g.	1	7	34	79	3	8	0	0	0	0	0	0	132

					7	Гime (r	ninut	es)					
Answer Options	5	10	15	20	25	30	35	40	45	50	55	hour or more	Total response count
right shoulder)													
Musculo-skeletal: 2 areas (e.g. both shoulders)	0	1	4	24	9	58	3	22	5	1	1	1	129
Musculo-skeletal: multiple joints (e.g. both hands and feet)	0	0	1	25	3	38	3	28	5	2	1	9	115

Appendix C – Questionnaire (pdf only)

The questions were designed by Nigel Thomson, SCoR Professional Officer for Ultrasound.

Ultrasound examination times survey

Welcome

Welcome to the Society and College of Radiographers' (SCoR) survey of ultrasound examination times in the UK. The purpose of this survey is to obtain information on current practice with regards to ultrasound examination times.

Please answer the questions in relation to your main employment if you have more than one employer. Your response to this survey will be kept confidential. The overall results will be published in the SCoR online document library at http://doc-lib.sor.org/.

The survey will take you between 10 and 15 minutes to complete. Please contact Nigel Thomson at nigelt@sor.org if you have any questions about this survey.

Examination times

The time for an examination should include assessing the ultrasound request, introductions, explanation, obtaining consent, performing the examination, discussing the findings with the patient, writing the report, archiving the images and attending to the after-care of the patient including arrangements for further appointments and/or investigations.

Reference: Guidelines for Professional Working Standards: Ultrasound Practice (2008) United Kingdom Association of Sonographers

All examinations as scheduled for sonographers on booked out-patient or GP referral lists. Please comment in the free text box if resources such as helpers are available that may affect your examination times.

Time allowed this examination should take? Early pregnancy unit (or equivalent) ultrasound examination in the first trimester	Time allowed this examination should take? Early pregnancy unit (or equivalent) ultrasound examination in the first trimester Early pregnancy unit (or equivalent) ultrasound examination in the first trimester ultrasound Early Anomaly Screening Programme (or equivalent) first trimester ultrasound Early Anomaly Screening Programme (or equivalent) 18w 0d to 20w 6d fetal Early Anomaly Screening Programme (or equivalent) 18w 0d to 20w 6d fetal Early Anomaly Screening Programme (or equivalent) 18w 0d to 20w 6d fetal Early Anomaly Screening Programme (or equivalent) 18w 0d to 20w 6d fetal Early Anomaly Screening Programme (or equivalent) 18w 0d to 20w 6d fetal Early Anomaly Screening Programme (or equivalent) 18w 0d to 20w 6d fetal Early Anomaly Screening Programme (or equivalent) 18w 0d to 20w 6d fetal Early Anomaly Screening Programme (or equivalent) 18w 0d to 20w 6d fetal Early Anomaly Screening Programme (or equivalent) 18w 0d to 20w 6d fetal Early Anomaly Screening Programme (or equivalent) 18w 0d to 20w 6d fetal Early Anomaly Screening Programme (or equivalent) 18w 0d to 20w 6d fetal Early Anomaly Screening Programme (or equivalent) 18w 0d to 20w 6d fetal Early Anomaly Screening Programme (or equivalent) 18w 0d to 20w 6d fetal Early Anomaly Screening Programme (or equivalent) 18w 0d to 20w 6d fetal Early Anomaly Screening Programme (or equivalent) 18w 0d to 20w 6d fetal Early Anomaly Screening Programme (or equivalent) 18w 0d to 20w 6d fetal Early Anomaly Screening Programme (or equivalent) 18w 0d to 20w 6d fetal Early Anomaly Screening Programme (or equivalent) 18w 0d to 20w 6d fetal	Time allowed this examination should take? Early pregnancy unit (or equivalent) ultrasound examination in the first trimester e.g. query 'viability', query ectopic) Fetal Anomaly Screening Programme (or equivalent) first trimester ultrasound examination between 11w and 13 w 6d to include nuchal translucency measurement as part of the combined test. Fetal Anomaly Screening Programme (or equivalent) 18w 0d to 20w 6d fetal anomaly Screening Programme (or equivalent) 18w 0d to 20w 6d fetal anomaly Screening Programme (or equivalent) 18w 0d to 20w 6d fetal anomaly scan, multiple. Growth' scan in the late second/ third trimester, singleton Growth' scan in the late second/ third trimester, multiple. Jupper abdominal ultrasound examination to include liver, biliary system, pancreas, widineys, spleen, aorta and retroperitoneum. Renal tract only, to include kidneys and bladder. Follow up known abdominal aortic aneurysm Female pelvic ultrasound examination including endovaginal scan Deep vein thrombosis, single lower limb, including calf veins Deep vein thrombosis, single lower limb, not including calf veins	arly pregnancy unit (or equivalent) ultrasound examination in the first trimester g. query 'viability', query ectopic) etal Anomaly Screening Programme (or equivalent) first trimester ultrasound xamination between 11w and 13 w 6d to include nuchal transfucency essaurement as part of the combined test. etal Anomaly Screening Programme (or equivalent) 18w 0d to 20w 6d fetal normaly scan, singleton. etal anomaly Screening Programme (or equivalent) 18w 0d to 20w 6d fetal normaly scan, multiple. Srowth' scan in the late second/ third trimester, multiple. per abdominal ultrasound examination to include liver, biliary system, pancreas, dineys, spleen, aorta and retropertoneum. enal tract only, to include kidneys and bladder. enal tract only, to include kidneys and bladder. enal tract only, to include axmination including endovaginal scan per abdomen and pelvis (female) including endovaginal scan per per before and pelvis (female) including endovaginal scan per per vein thrombosis, single lower limb, including calf veins eep vein thrombosis, single lower limb, not including calf veins eep vein thrombosis, single lower limb, not including calf veins eep vein thrombosis, single lower limb, not including calf veins eep vein thrombosis, single lower limb, not including calf veins eep vein thrombosis, single lower limb, not including calf veins eep vein thrombosis, single lower limb, not including calf veins eep vein thrombosis, single lower limb, not including calf veins eep vein thrombosis, single lower limb, not including calf veins eep vein thrombosis, single lower limb, not including calf veins eep vein thrombosis, single lower limb, not including calf veins eep vein thrombosis, single lower limb, not including calf veins eep vein thrombosis, single lower limb, not including calf veins exists hyroid arotid Doppler busculo-skeletal: 1 area (e.g. right shoulder) busculo-skeletal: 2 areas (e.g. both shoulders) busculo-skeletal: 2 areas (e.g. both shoulders) loudid you like to add any comments about your respon	Time allowed this examination should take? Time allowed this examination to take? Time allowed this examination should take? Time allowed this examination to take? Time allowed this examination to the first trimester ultrasound a camination between 11 w and 13 w 6d to include nuchal translucency assurement as part of the combined test. Time allowed this examination to the first trimester ultrasound the action of the combined test. Time allowed this examination to the first trimester ultrasound the action of the combined test. Time allowed this examination to take and the combined test. Time allowed this examination to the combined test. Time allowed this examination to the combined test. Time allowed this examination to take and the combined test. Time allowed this examination to take and the combined test. Time allowed this examination to take and the combined test. Time allowed this examination to action the combined test. Time allowed this examination to action the combined test. Time allowed this examination to action the combined test. Time allowed this examination to action the combined test. Time allowed this examination to action the combined test. Time allowed this examination to the comb			hat apply)
e.g. query 'viability', query ectopic)	e.g. query 'viability', query ectopic)	e.g. query 'viability', query ectopic)	etal Anomaly Screening Programme (or equivalent) first trimester ultrasound xamination between 11 w and 13 w 6d to include nuchal translucency easurement as part of the combined test. etal Anomaly Screening Programme (or equivalent) 18w 0d to 20w 6d fetal	atal Anomaly Screening Programme (or equivalent) first trimester ultrasound amination between 11 w and 13 w 6d to include nuchal translucency assurement as part of the combined test. atal Anomaly Screening Programme (or equivalent) 18w 0d to 20w 6d fetal promaly scan, singleton. atal anomaly Screening Programme (or equivalent) 18w 0d to 20w 6d fetal promaly scan, multiple. atal anomaly Screening Programme (or equivalent) 18w 0d to 20w 6d fetal promaly scan, multiple. atal anomaly Screening Programme (or equivalent) 18w 0d to 20w 6d fetal promaly scan, multiple. atal anomaly Screening Programme (or equivalent) 18w 0d to 20w 6d fetal promaly scan, multiple. atal anomaly Screening Programme (or equivalent) 18w 0d to 20w 6d fetal promaly scan, multiple. atal Anomaly Screening Programme (or equivalent) 18w 0d to 20w 6d fetal promaly scan, include the scan multiple. atal Anomaly Screening Programme (or equivalent) 18w 0d to 20w 6d fetal promaly scan, including endowalinal scan promaly scan in the late second/ third trimester, multiple. atal Anomaly Screening Programme (or equivalent) 18w 0d to 20w 6d fetal promaly scan including endowalinal ultrasound examination to include liver, biliary system, pancreas, promaly scan in the late second/ third trimester, multiple. atal Anomaly Screening Programme (or equivalent) promaly scan, including endowalinal scan promaly scan including endowalinal scan promaly scan and retroperitoneum. atal Anomaly Screening Programme (or equivalent) promaly scan including endowalinal scan promaly scan including endowalinal scan promaly scan promaly scan promaly scan including endowalinal scan promaly scan promaly scan including endowalinal scan promaly scan including		Time allowed	
examination between 11w and 13 w 6d to include nuchal translucency measurement as part of the combined test. Fetal Anomaly Screening Programme (or equivalent) 18w 0d to 20w 6d fetal anomaly scan, singleton. Fetal anomaly Screening Programme (or equivalent) 18w 0d to 20w 6d fetal anomaly scan, multiple. Growth' scan in the late second/ third trimester, singleton Growth' scan in the late second/ third trimester, multiple. Jupper abdominal ultrasound examination to include liver, biliary system, pancreas, didneys, spleen, aorta and retroperitoneum. Renal tract only, to include kidneys and bladder. Female pelvic ultrasound examination including endovaginal scan Jupper abdomen and pelvis (female) including endovaginal scan Jupper abdomen and pelvis (female) including endovaginal scan Jupper vein thrombosis, single lower limb, including calf veins Deep vein thrombosis, single lower limb, not including calf veins Festes Flyroid Musculo-skeletal: 1 area (e.g. right shoulder) Musculo-skeletal: 2 areas (e.g. both shoulders) Musculo-skeletal: multiple joints (e.g. both hands and feet) Would you like to add any comments about your responses above?	examination between 11w and 13 w 6d to include nuchal translucency measurement as part of the combined test. Fetal Anomaly Screening Programme (or equivalent) 18w 0d to 20w 6d fetal anomaly scan, singleton. Fetal anomaly Screening Programme (or equivalent) 18w 0d to 20w 6d fetal anomaly scan, multiple. Growth' scan in the late second/ third trimester, singleton Growth' scan in the late second/ third trimester, multiple. Jupper abdominal ultrasound examination to include liver, billary system, pancreas, didneys, spleen, aorta and retroperitoneum. Renal tract only, to include kidneys and bladder. Female pelvic ultrasound examination including endovaginal scan Jupper abdomen and pelvis (female) including endovaginal scan Jupper abdomen and pelvis (female) including endovaginal scan Jupper abdomen and pelvis (female) including endovaginal scan Jupper vein thrombosis, single lower limb, including calf veins Deep vein thrombosis, single lower limb, not including calf veins Festes Fryroid Carotid Doppler Musculo-skeletal: 1 area (e.g. right shoulder) Musculo-skeletal: 2 areas (e.g. both shoulders) Musculo-skeletal: multiple joints (e.g. both hands and feet) Would you like to add any comments about your responses above?	examination between 11w and 13 w 6d to include nuchal translucency measurement as part of the combined test. Fetal Anomaly Screening Programme (or equivalent) 18w 0d to 20w 6d fetal anomaly scan, singleton. Fetal anomaly Screening Programme (or equivalent) 18w 0d to 20w 6d fetal anomaly scan, multiple. Growth' scan in the late second/ third trimester, singleton Growth' scan in the late second/ third trimester, multiple. Jupper abdominal ultrasound examination to include liver, billary system, pancreas, didneys, spleen, aorta and retroperitoneum. Renal tract only, to include kidneys and bladder. Female pelvic ultrasound examination including endovaginal scan Jupper abdomen and pelvis (female) including endovaginal scan Jupper abdomen and pelvis (female) including endovaginal scan Jupper abdomen and pelvis (female) including endovaginal scan Jupper vein thrombosis, single lower limb, including calf veins Deep vein thrombosis, single lower limb, not including calf veins Festes Fryroid Carotid Doppler Musculo-skeletal: 1 area (e.g. right shoulder) Musculo-skeletal: 2 areas (e.g. both shoulders) Musculo-skeletal: multiple joints (e.g. both hands and feet) Would you like to add any comments about your responses above?	xamination between 11w and 13 w 6d to include nuchal translucency easurement as part of the combined test. tetal Anomaly Screening Programme (or equivalent) 18w 0d to 20w 6d fetal nomaly scan, singleton. etal anomaly Screening Programme (or equivalent) 18w 0d to 20w 6d fetal promaly scan, multiple. strowth' scan in the late second/ third trimester, singleton strowth' scan in the late second/ third trimester, multiple. pper abdominal ultrasound examination to include liver, biliary system, pancreas, dineys, spleen, aorta and retroperitoneum. enal tract only, to include kidneys and bladder. ollow up known abdominal aortic aneurysm emale pelvic ultrasound examination including endovaginal scan pper abdomen and pelvis (female) including endovaginal scan pper abdomen and pelvis (female) including endovaginal scan eep vein thrombosis, single lower limb, not including calf veins eep vein thrombosis, single lower limb, not including calf veins esistes provid arotid Doppler usculo-skeletal: 1 area (e.g. right shoulder) usculo-skeletal: 2 areas (e.g. both shoulders) usculo-skeletal: multiple joints (e.g. both hands and feet) fould you like to add any comments about your responses above?	camination between 11w and 13 w 6d to include nuchal translucency easurement as part of the combined test. stall anomaly Screening Programme (or equivalent) 18w 0d to 20w 6d fetal promaly scan, singleton. stall anomaly Screening Programme (or equivalent) 18w 0d to 20w 6d fetal promaly scan, multiple. strowth' scan in the late second/ third trimester, singleton per abdominal ultrasound examination to include liver, biliary system, pancreas, per abdominal ultrasound examination to include liver, biliary system, pancreas, per abdominal ultrasound examination including endovaginal scan per abdomen and pelvic ultrasound examination including endovaginal scan per abdomen and pelvic ultrasound examination including endovaginal scan per per biliary system, pancreas, per per abdomen and pelvis (female) including endovaginal scan per per biliary system, pancreas, per		•	_
Anomaly scan, singleton. Tetal anomaly Screening Programme (or equivalent) 18w 0d to 20w 6d fetal	anomaly scan, singleton. Tetal anomaly Screening Programme (or equivalent) 18w 0d to 20w 6d fetal Inomaly scan, multiple. Growth' scan in the late second/ third trimester, singleton Growth' scan in the late second/ third trimester, multiple. Inper abdominal ultrasound examination to include liver, biliary system, pancreas, indices, spleen, aorta and retroperitoneum. Renal tract only, to include kidneys and bladder. Follow up known abdominal aortic aneurysm Female pelvic ultrasound examination including endovaginal scan Inper abdomen and pelvis (female) including endovaginal scan Inper abdomen and pelvis (female) including calf veins Inper vein thrombosis, single lower limb, including calf veins Inper vein thrombosis, single lower limb, not including calf veins Inper vein thrombosis, single lower limb, not including calf veins Inper vein thrombosis, single lower limb, not including calf veins Inper vein thrombosis, single lower limb, not including calf veins Inper vein thrombosis, single lower limb, not including calf veins Inper vein thrombosis, single lower limb, not including calf veins Inper vein thrombosis, single lower limb, not including calf veins Inper vein thrombosis, single lower limb, not including calf veins Inper vein thrombosis, single lower limb, not including calf veins Inper vein thrombosis, single lower limb, not including calf veins Inper vein thrombosis, single lower limb, not including calf veins Inper vein thrombosis, single lower limb, not including calf veins Inper vein thrombosis, single lower limb, not including calf veins Inper vein thrombosis, single lower limb, not including calf veins Inper vein thrombosis, single lower limb, not including calf veins Inper vein thrombosis, single lower limb, not including calf veins Inper vein thrombosis, single lower limb, not including calf veins Inper vein thrombosis, single lower limb, not including calf veins Inper vein thrombosis, single lower limb, not including calf veins Inper vein thrombosis, single lower li	anomaly scan, singleton. Tetal anomaly Screening Programme (or equivalent) 18w 0d to 20w 6d fetal Inomaly scan, multiple. Growth' scan in the late second/ third trimester, singleton Growth' scan in the late second/ third trimester, multiple. Inper abdominal ultrasound examination to include liver, biliary system, pancreas, indices, spleen, aorta and retroperitoneum. Renal tract only, to include kidneys and bladder. Follow up known abdominal aortic aneurysm Female pelvic ultrasound examination including endovaginal scan Inper abdomen and pelvis (female) including endovaginal scan Inper abdomen and pelvis (female) including calf veins Inper vein thrombosis, single lower limb, including calf veins Inper vein thrombosis, single lower limb, not including calf veins Inper vein thrombosis, single lower limb, not including calf veins Inper vein thrombosis, single lower limb, not including calf veins Inper vein thrombosis, single lower limb, not including calf veins Inper vein thrombosis, single lower limb, not including calf veins Inper vein thrombosis, single lower limb, not including calf veins Inper vein thrombosis, single lower limb, not including calf veins Inper vein thrombosis, single lower limb, not including calf veins Inper vein thrombosis, single lower limb, not including calf veins Inper vein thrombosis, single lower limb, not including calf veins Inper vein thrombosis, single lower limb, not including calf veins Inper vein thrombosis, single lower limb, not including calf veins Inper vein thrombosis, single lower limb, not including calf veins Inper vein thrombosis, single lower limb, not including calf veins Inper vein thrombosis, single lower limb, not including calf veins Inper vein thrombosis, single lower limb, not including calf veins Inper vein thrombosis, single lower limb, not including calf veins Inper vein thrombosis, single lower limb, not including calf veins Inper vein thrombosis, single lower limb, not including calf veins Inper vein thrombosis, single lower li	nomaly scan, singleton. etal anomaly Screening Programme (or equivalent) 18w 0d to 20w 6d fetal promaty scan, multiple. Strowth' scan in the late second/ third trimester, singleton strowth' scan in the late second/ third trimester, multiple. pper abdominal ultrasound examination to include liver, biliary system, pancreas, during, spleen, aorta and retroperitoneum. enal tract only, to include kidneys and bladder. collow up known abdominal aortic aneurysm emale pelvic ultrasound examination including endovaginal scan pper abdomen and pelvis (female) including endovaginal scan pper abdomen and pelvis (female) including calf veins eep vein thrombosis, single lower limb, including calf veins eep vein thrombosis, single lower limb, not including calf veins estes phyroid arotid Doppler pusculo-skeletal: 1 area (e.g. right shoulder) pusculo-skeletal: 2 areas (e.g. both shoulders) pusculo-skeletal: multiple joints (e.g. both hands and feet) fould you like to add any comments about your responses above?	nomaly scan, singleton. Interest anomaly Screening Programme (or equivalent) 18w 0d to 20w 6d fetal	xamination between 11w and 13 w 6d to include nuchal translucency	v	\rightarrow
Anomaly scan, multiple. Growth' scan in the late second/ third trimester, singleton Growth' scan in the late second/ third trimester, multiple. Upper abdominal ultrasound examination to include liver, billary system, pancreas, cidneys, spleen, aorta and retroperitoneum. Renal tract only, to include kidneys and bladder. Follow up known abdominal aortic aneurysm Female pelvic ultrasound examination including endovaginal scan Upper abdomen and pelvis (female) including endovaginal scan Deep vein thrombosis, single lower limb, including calf veins Deep vein thrombosis, single lower limb, not including calf veins Festes Fryroid Carotid Doppler Musculo-skeletal: 1 area (e.g. right shoulders) Musculo-skeletal: 2 areas (e.g. both shoulders) Musculo-skeletal: multiple joints (e.g. both hands and feet) Vould you like to add any comments about your responses above?	Anomaly scan, multiple. Growth' scan in the late second/ third trimester, singleton Growth' scan in the late second/ third trimester, multiple. Upper abdominal ultrasound examination to include liver, billary system, pancreas, cidneys, spleen, aorta and retroperitoneum. Renal tract only, to include kidneys and bladder. Follow up known abdominal aortic aneurysm Female pelvic ultrasound examination including endovaginal scan Upper abdomen and pelvis (female) including endovaginal scan Deep vein thrombosis, single lower limb, including calf veins Deep vein thrombosis, single lower limb, not including calf veins Festes Fryroid Carotid Doppler Musculo-skeletal: 1 area (e.g. right shoulders) Musculo-skeletal: 2 areas (e.g. both shoulders) Wusculo-skeletal: multiple joints (e.g. both hands and feet) Vould you like to add any comments about your responses above?	Anomaly scan, multiple. Growth' scan in the late second/ third trimester, singleton Growth' scan in the late second/ third trimester, multiple. Upper abdominal ultrasound examination to include liver, billary system, pancreas, cidneys, spleen, aorta and retroperitoneum. Renal tract only, to include kidneys and bladder. Follow up known abdominal aortic aneurysm Female pelvic ultrasound examination including endovaginal scan Upper abdomen and pelvis (female) including endovaginal scan Deep vein thrombosis, single lower limb, including calf veins Deep vein thrombosis, single lower limb, not including calf veins Festes Fryroid Carotid Doppler Musculo-skeletal: 1 area (e.g. right shoulders) Musculo-skeletal: 2 areas (e.g. both shoulders) Wusculo-skeletal: multiple joints (e.g. both hands and feet) Vould you like to add any comments about your responses above?	nomaly scan, multiple. Srowth' scan in the late second/ third trimester, singleton Srowth' scan in the late second/ third trimester, multiple. Speeper abdominal ultrasound examination to include liver, biliary system, pancreas, dineys, spleen, aorta and retroperitoneum. Senal tract only, to include kidneys and bladder. Sollow up known abdominal aortic aneurysm Semale pelvic ultrasound examination including endovaginal scan Speeper abdomen and pelvis (female) including endovaginal scan Speeper vein thrombosis, single lower limb, including calf veins Seep vein thrombosis, single lower limb, not including calf veins Sestes Speeper vein thrombosis, single lower limb, not including calf veins Sestes Speeper vein thrombosis, single lower limb, not including calf veins Sestes Speeper vein thrombosis, single lower limb, not including calf veins Sestes Speeper vein thrombosis, single lower limb, not including calf veins Sestes Speeper vein thrombosis, single lower limb, not including calf veins Speeper vein thrombosis, single lower limb, not including calf veins Speeper vein thrombosis, single lower limb, not including calf veins Speeper vein thrombosis, single lower limb, not including calf veins Speeper vein thrombosis, single lower limb, not including calf veins Speeper vein thrombosis, single lower limb, not including calf veins Speeper vein thrombosis, single lower limb, not including calf veins Speeper vein thrombosis, single lower limb, not including calf veins Speeper vein thrombosis, single lower limb, not including calf veins Speeper vein thrombosis, single lower limb, not including calf veins Speeper vein thrombosis, single lower limb, not including calf veins Speeper vein thrombosis, single lower limb, not including calf veins Speeper vein thrombosis, single lower limb, not including calf veins Speeper vein thrombosis, single lower limb, not including calf veins Speeper vein thrombosis, single lower limb, not including calf veins Speeper vein thrombosis, single lower limb, n	nomaly scan, multiple. Irrowth' scan in the late second/ third trimester, singleton Irrowth' scan in the late second/ third trimester, multiple. Irrowth' scan in the late second/ third trimester, multiple. Irrowth' scan in the late second/ third trimester, multiple. Irrowth' scan in the late second/ third trimester, multiple. Irrowth' scan in the late second/ third trimester, multiple. Irrowth' scan in the late second/ third trimester, multiple. Irrowth' scan in the late second/ third trimester, multiple. Irrowth' scan in the late second/ third trimester, singleton Irrowth' scan in the late second/ third trimester, singleton Irrowth' scan in the late second/ third trimester, singleton Irrowth' scan in the late second/ third trimester, singleton Irrowth' scan in the late second/ third trimester, singleton Irrowth' scan in the late second/ third trimester, singleton Irrowth' scan in the late second/ third trimester, singleton Irrowth' scan in the late second/ third trimester, singleton Irrowth' scan in the late second/ third trimester, singleton Irrowth' scan in the late second/ third trimester, multiple. Irrowth' scan in the late second/ third trimester, multiple. Irrowth' scan in the late second/ third trimester, multiple. Irrowth' scan in the late second/ the second in the late second/ in the late secon		V	•
Growth' scan in the late second/ third trimester, multiple. Upper abdominal ultrasound examination to include liver, biliary system, pancreas, didneys, spleen, aorta and retroperitoneum. Renal tract only, to include kidneys and bladder. Follow up known abdominal aortic aneurysm Female pelvic ultrasound examination including endovaginal scan Upper abdomen and pelvis (female) including endovaginal scan Upper abdomen and pelvis (female) including endovaginal scan Deep vein thrombosis, single lower limb, including calf veins Deep vein thrombosis, single lower limb, not including calf veins Festes Upper abdomen and pelvis (female) including calf veins Deep vein thrombosis, single lower limb, not including calf veins Festes Upper abdomen and pelvis (female) including calf veins Deep vein thrombosis, single lower limb, not including calf veins Festes Upper abdomen and pelvis (female) including calf veins Festes Upper abdomen and pelvis (female) including calf veins Festes Upper abdomen and pelvis (female) including calf veins Festes Upper abdomen and pelvis (female) including calf veins Festes Upper abdomen and pelvis (female) including calf veins Festes Upper abdomen and pelvis (female) including calf veins Upper abdomen	Growth' scan in the late second/ third trimester, multiple. Upper abdominal ultrasound examination to include liver, biliary system, pancreas, didneys, spleen, aorta and retroperitoneum. Renal tract only, to include kidneys and bladder. Follow up known abdominal aortic aneurysm Female pelvic ultrasound examination including endovaginal scan Upper abdomen and pelvis (female) including endovaginal scan Upper abdomen and pelvis (female) including calf veins Deep vein thrombosis, single lower limb, including calf veins Deep vein thrombosis, single lower limb, not including calf veins Festes Upper abdomen and pelvis (female) including calf veins Deep vein thrombosis, single lower limb, not including calf veins Festes Upper abdomen and pelvis (female) including calf veins Deep vein thrombosis, single lower limb, not including calf veins Festes Upper abdominal ultrasound examination to including calf veins Upper abdominal ultrasound examination to including endovaginal scan Upper abdominal ultrasound examination including endovaginal scan Upper abdomen endovaginal scan	Growth' scan in the late second/ third trimester, multiple. Upper abdominal ultrasound examination to include liver, biliary system, pancreas, didneys, spleen, aorta and retroperitoneum. Renal tract only, to include kidneys and bladder. Follow up known abdominal aortic aneurysm Female pelvic ultrasound examination including endovaginal scan Upper abdomen and pelvis (female) including endovaginal scan Upper abdomen and pelvis (female) including calf veins Deep vein thrombosis, single lower limb, including calf veins Deep vein thrombosis, single lower limb, not including calf veins Testes Upper abdomen and pelvis (female) including calf veins Deep vein thrombosis, single lower limb, not including calf veins Deep vein thrombosis, single lower limb, not including calf veins Deep vein thrombosis, single lower limb, not including calf veins Deep vein thrombosis, single lower limb, not including calf veins Deep vein thrombosis, single lower limb, not including calf veins Deep vein thrombosis, single lower limb, not including calf veins Deep vein thrombosis, single lower limb, not including calf veins Deep vein thrombosis, single lower limb, not including calf veins Deep vein thrombosis, single lower limb, not including calf veins Deep vein thrombosis, single lower limb, not including calf veins Deep vein thrombosis, single lower limb, not including calf veins Deep vein thrombosis, single lower limb, not including calf veins Deep vein thrombosis, single lower limb, not including calf veins Deep vein thrombosis, single lower limb, not including calf veins Deep vein thrombosis, single lower limb, not including calf veins Deep vein thrombosis, single lower limb, not including calf veins Deep vein thrombosis, single lower limb, not including calf veins Deep vein thrombosis, single lower limb, not including calf veins Deep vein thrombosis, single lower limb, not including calf veins Deep vein thrombosis, single lower limb, not including calf veins Deep vein thrombosis, single lower limb, not i	Strowth's can in the late second/ third trimester, multiple. pper abdominal ultrasound examination to include liver, biliary system, pancreas, dneys, spleen, aorta and retroperitoneum. enal tract only, to include kidneys and bladder. collow up known abdominal aortic aneurysm emale pelvic ultrasound examination including endovaginal scan pper abdomen and pelvis (female) including endovaginal scan eep vein thrombosis, single lower limb, including calf veins eep vein thrombosis, single lower limb, not including calf veins estes phyroid arotid Doppler fusculo-skeletal: 1 area (e.g. right shoulder) fusculo-skeletal: 2 areas (e.g. both shoulders) fusculo-skeletal: multiple joints (e.g. both hands and feet) fould you like to add any comments about your responses above?	proper abdominal ultrasound examination to include liver, biliary system, pancreas, defensely, spleen, aorta and retroperitoneum. Penal tract only, to include kidneys and bladder. Penal tract only, to include kidneys and blader. Penal tract only, to including endovaginal scan		V	
Upper abdominal ultrasound examination to include liver, billiary system, pancreas, didneys, spleen, aorta and retroperitoneum. Renal tract only, to include kidneys and bladder. Follow up known abdominal aortic aneurysm Female pelvic ultrasound examination including endovaginal scan Upper abdomen and pelvis (female) including endovaginal scan Deep vein thrombosis, single lower limb, including calf veins Deep vein thrombosis, single lower limb, not including calf veins Festes Filtyroid Carotid Doppler Musculo-skeletal: 1 area (e.g. right shoulder) Musculo-skeletal: 2 areas (e.g. both shoulders) Would you like to add any comments about your responses above?	Upper abdominal ultrasound examination to include liver, billary system, pancreas, didneys, spleen, aorta and retroperitoneum. Renal tract only, to include kidneys and bladder. Follow up known abdominal aortic aneurysm Female pelvic ultrasound examination including endovaginal scan Upper abdomen and pelvis (female) including endovaginal scan Deep vein thrombosis, single lower limb, including calf veins Deep vein thrombosis, single lower limb, not including calf veins Festes Finyroid Carotid Doppler Musculo-skeletal: 1 area (e.g. right shoulder) Musculo-skeletal: 2 areas (e.g. both shoulders) Would you like to add any comments about your responses above?	Upper abdominal ultrasound examination to include liver, biliary system, pancreas, didneys, spleen, aorta and retroperitoneum. Renal tract only, to include kidneys and bladder. Follow up known abdominal aortic aneurysm Female pelvic ultrasound examination including endovaginal scan Upper abdomen and pelvis (female) including endovaginal scan Deep vein thrombosis, single lower limb, including calf veins Deep vein thrombosis, single lower limb, not including calf veins Festes Filtyroid Carotid Doppler Musculo-skeletal: 1 area (e.g. right shoulder) Musculo-skeletal: 2 areas (e.g. both shoulders) Would you like to add any comments about your responses above?	pper abdominal ultrasound examination to include liver, biliary system, pancreas, dneys, spleen, aorta and retroperitoneum. enal tract only, to include kidneys and bladder. collow up known abdominal aortic aneurysm emale pelvic ultrasound examination including endovaginal scan pper abdomen and pelvis (female) including endovaginal scan pper abdomen and pelvis (female) including calf veins eep vein thrombosis, single lower limb, including calf veins eep vein thrombosis, single lower limb, not including calf veins esstes phyroid arotid Doppler pusculo-skeletal: 1 area (e.g. right shoulder) pusculo-skeletal: 2 areas (e.g. both shoulders) pusculo-skeletal: multiple joints (e.g. both hands and feet) fould you like to add any comments about your responses above?	pper abdominal ultrasound examination to include liver, biliary system, pancreas, dneys, spleen, aorta and retroperitoneum. enal tract only, to include kidneys and bladder. pllow up known abdominal aortic aneurysm emale pelvic ultrasound examination including endovaginal scan pper abdomen and pelvis (female) including endovaginal scan pper abdomen and pelvis (female) including calf veins eep vein thrombosis, single lower limb, including calf veins eep vein thrombosis, single lower limb, not including calf veins eep vein thrombosis, single lower limb, not including calf veins estes pryorid arotid Doppler usculo-skeletal: 1 area (e.g. right shoulder) usculo-skeletal: 2 areas (e.g. both shoulders) usculo-skeletal: multiple joints (e.g. both hands and feet) could you like to add any comments about your responses above?	Growth' scan in the late second/ third trimester, singleton	~	V
Renal tract only, to include kidneys and bladder. Feollow up known abdominal aortic aneurysm Female pelvic ultrasound examination including endovaginal scan Upper abdomen and pelvis (female) including endovaginal scan Deep vein thrombosis, single lower limb, including calf veins Deep vein thrombosis, single lower limb, not including calf veins Festes Thyroid Carotid Doppler Musculo-skeletal: 1 area (e.g. right shoulder) Musculo-skeletal: 2 areas (e.g. both shoulders) Would you like to add any comments about your responses above?	Renal tract only, to include kidneys and bladder. Feollow up known abdominal aortic aneurysm Female pelvic ultrasound examination including endovaginal scan Upper abdomen and pelvis (female) including endovaginal scan Deep vein thrombosis, single lower limb, including calf veins Deep vein thrombosis, single lower limb, not including calf veins Festes Fryroid Carotid Doppler Musculo-skeletal: 1 area (e.g. right shoulder) Musculo-skeletal: 2 areas (e.g. both shoulders) Would you like to add any comments about your responses above?	Renal tract only, to include kidneys and bladder. Feollow up known abdominal aortic aneurysm Female pelvic ultrasound examination including endovaginal scan Upper abdomen and pelvis (female) including endovaginal scan Deep vein thrombosis, single lower limb, including calf veins Deep vein thrombosis, single lower limb, not including calf veins Festes Fryroid Carotid Doppler Musculo-skeletal: 1 area (e.g. right shoulder) Musculo-skeletal: 2 areas (e.g. both shoulders) Would you like to add any comments about your responses above?	dneys, spleen, aorta and retroperitoneum. enal tract only, to include kidneys and bladder. ollow up known abdominal aortic aneurysm emale pelvic ultrasound examination including endovaginal scan pper abdomen and pelvis (female) including endovaginal scan eep vein thrombosis, single lower limb, including calf veins eep vein thrombosis, single lower limb, not including calf veins esetes hyroid arotid Doppler lusculo-skeletal: 1 area (e.g. right shoulder) lusculo-skeletal: 2 areas (e.g. both shoulders) lusculo-skeletal: multiple joints (e.g. both hands and feet) Jould you like to add any comments about your responses above?	dneys, spleen, aorta and retroperitoneum. enal tract only, to include kidneys and bladder. pollow up known abdominal aortic aneurysm emale pelvic ultrasound examination including endovaginal scan pper abdomen and pelvis (female) including endovaginal scan eep vein thrombosis, single lower limb, including calf veins eep vein thrombosis, single lower limb, not including calf veins eep vein thrombosis, single lower limb, not including calf veins estes invoid arotid Doppler usculo-skeletal: 1 area (e.g. right shoulder) usculo-skeletal: 2 areas (e.g. both shoulders) usculo-skeletal: multiple joints (e.g. both hands and feet) fould you like to add any comments about your responses above?	Growth' scan in the late second/ third trimester, multiple.	_	V
Follow up known abdominal aortic aneurysm Female pelvic ultrasound examination including endovaginal scan Upper abdomen and pelvis (female) including endovaginal scan Deep vein thrombosis, single lower limb, including calf veins Deep vein thrombosis, single lower limb, not including calf veins Deep vein thrombosis, single lower limb, not including calf veins Festes Thyroid Carotid Doppler Musculo-skeletal: 1 area (e.g. right shoulder) Musculo-skeletal: 2 areas (e.g. both shoulders) Musculo-skeletal: multiple joints (e.g. both hands and feet) Would you like to add any comments about your responses above?	Follow up known abdominal aortic aneurysm Female pelvic ultrasound examination including endovaginal scan Upper abdomen and pelvis (female) including endovaginal scan Deep vein thrombosis, single lower limb, including calf veins Deep vein thrombosis, single lower limb, not including calf veins Deep vein thrombosis, single lower limb, not including calf veins Festes Thyroid Carotid Doppler Musculo-skeletal: 1 area (e.g. right shoulder) Musculo-skeletal: 2 areas (e.g. both shoulders) Musculo-skeletal: multiple joints (e.g. both hands and feet) Would you like to add any comments about your responses above?	Follow up known abdominal aortic aneurysm Female pelvic ultrasound examination including endovaginal scan Upper abdomen and pelvis (female) including endovaginal scan Deep vein thrombosis, single lower limb, including calf veins Deep vein thrombosis, single lower limb, not including calf veins Deep vein thrombosis, single lower limb, not including calf veins Festes Thyroid Carotid Doppler Musculo-skeletal: 1 area (e.g. right shoulder) Musculo-skeletal: 2 areas (e.g. both shoulders) Musculo-skeletal: multiple joints (e.g. both hands and feet) Would you like to add any comments about your responses above?	collow up known abdominal aortic aneurysm emale pelvic ultrasound examination including endovaginal scan pper abdomen and pelvis (female) including endovaginal scan eep vein thrombosis, single lower limb, including calf veins eep vein thrombosis, single lower limb, not including calf veins eep vein thrombosis, single lower limb, not including calf veins estes hyroid arotid Doppler tusculo-skeletal: 1 area (e.g. right shoulder) tusculo-skeletal: 2 areas (e.g. both shoulders) tusculo-skeletal: multiple joints (e.g. both hands and feet) Vould you like to add any comments about your responses above?	collow up known abdominal aortic aneurysm emale pelvic ultrasound examination including endovaginal scan pper abdomen and pelvis (female) including endovaginal scan eep vein thrombosis, single lower limb, including calf veins eep vein thrombosis, single lower limb, not including calf veins eep vein thrombosis, single lower limb, not including calf veins eep vein thrombosis, single lower limb, not including calf veins expression arotid Doppler usculo-skeletal: 1 area (e.g. right shoulder) usculo-skeletal: 2 areas (e.g. both shoulders) usculo-skeletal: multiple joints (e.g. both hands and feet) avoid you like to add any comments about your responses above?		•	•
Female pelvic ultrasound examination including endovaginal scan Upper abdomen and pelvis (female) including endovaginal scan Deep vein thrombosis, single lower limb, including calf veins Deep vein thrombosis, single lower limb, not including calf veins Testes Thyroid Carotid Doppler Wusculo-skeletal: 1 area (e.g. right shoulder) Musculo-skeletal: 2 areas (e.g. both shoulders) Wusculo-skeletal: multiple joints (e.g. both hands and feet) Vould you like to add any comments about your responses above?	Female pelvic ultrasound examination including endovaginal scan Upper abdomen and pelvis (female) including endovaginal scan Deep vein thrombosis, single lower limb, including calf veins Deep vein thrombosis, single lower limb, not including calf veins Festes Thyroid Carotid Doppler Musculo-skeletal: 1 area (e.g. right shoulder) Musculo-skeletal: 2 areas (e.g. both shoulders) Musculo-skeletal: multiple joints (e.g. both hands and feet) Would you like to add any comments about your responses above?	Female pelvic ultrasound examination including endovaginal scan Upper abdomen and pelvis (female) including endovaginal scan Deep vein thrombosis, single lower limb, including calf veins Deep vein thrombosis, single lower limb, not including calf veins Testes Thyroid Carotid Doppler Wusculo-skeletal: 1 area (e.g. right shoulder) Musculo-skeletal: 2 areas (e.g. both shoulders) Wusculo-skeletal: multiple joints (e.g. both hands and feet) Vould you like to add any comments about your responses above?	emale pelvic ultrasound examination including endovaginal scan pper abdomen and pelvis (female) including endovaginal scan eep vein thrombosis, single lower limb, including calf veins eep vein thrombosis, single lower limb, not including calf veins eep vein thrombosis, single lower limb, not including calf veins estes hyroid arotid Doppler dusculo-skeletal: 1 area (e.g. right shoulder) dusculo-skeletal: 2 areas (e.g. both shoulders) dusculo-skeletal: multiple joints (e.g. both hands and feet) doubt you like to add any comments about your responses above?	emale pelvic ultrasound examination including endovaginal scan pper abdomen and pelvis (female) including endovaginal scan eep vein thrombosis, single lower limb, including calf veins eep vein thrombosis, single lower limb, not including calf veins eep vein thrombosis, single lower limb, not including calf veins estes hyroid arotid Doppler usculo-skeletal: 1 area (e.g. right shoulder) usculo-skeletal: 2 areas (e.g. both shoulders) usculo-skeletal: multiple joints (e.g. both hands and feet) fould you like to add any comments about your responses above?	lenal tract only, to include kidneys and bladder.	V	•
Upper abdomen and pelvis (female) including endovaginal scan Deep vein thrombosis, single lower limb, including calf veins Deep vein thrombosis, single lower limb, not including calf veins Testes Thyroid Carotid Doppler Musculo-skeletal: 1 area (e.g. right shoulder) Musculo-skeletal: 2 areas (e.g. both shoulders) Musculo-skeletal: multiple joints (e.g. both hands and feet) Would you like to add any comments about your responses above?	Upper abdomen and pelvis (female) including endovaginal scan Deep vein thrombosis, single lower limb, including calf veins Deep vein thrombosis, single lower limb, not including calf veins Festes Thyroid Carotid Doppler Musculo-skeletal: 1 area (e.g. right shoulder) Musculo-skeletal: 2 areas (e.g. both shoulders) Musculo-skeletal: multiple joints (e.g. both hands and feet) Would you like to add any comments about your responses above?	Upper abdomen and pelvis (female) including endovaginal scan Deep vein thrombosis, single lower limb, including calf veins Deep vein thrombosis, single lower limb, not including calf veins Testes Thyroid Carotid Doppler Musculo-skeletal: 1 area (e.g. right shoulder) Musculo-skeletal: 2 areas (e.g. both shoulders) Musculo-skeletal: multiple joints (e.g. both hands and feet) Would you like to add any comments about your responses above?	pper abdomen and pelvis (female) including endovaginal scan eep vein thrombosis, single lower limb, including calf veins eep vein thrombosis, single lower limb, not including calf veins eestes hyroid arotid Doppler dusculo-skeletal: 1 area (e.g. right shoulder) dusculo-skeletal: 2 areas (e.g. both shoulders) dusculo-skeletal: multiple joints (e.g. both hands and feet) fould you like to add any comments about your responses above?	pper abdomen and pelvis (female) including endovaginal scan eep vein thrombosis, single lower limb, including calf veins eep vein thrombosis, single lower limb, not including calf veins eep vein thrombosis, single lower limb, not including calf veins estes nyroid arotid Doppler usculo-skeletal: 1 area (e.g. right shoulder) usculo-skeletal: 2 areas (e.g. both shoulders) usculo-skeletal: multiple joints (e.g. both hands and feet) fould you like to add any comments about your responses above?	ollow up known abdominal aortic aneurysm	T	V
Deep vein thrombosis, single lower limb, not including calf veins Deep vein thrombosis, single lower limb, not including calf veins Testes Thyroid Carotid Doppler Musculo-skeletal: 1 area (e.g. right shoulder) Musculo-skeletal: 2 areas (e.g. both shoulders) Musculo-skeletal: multiple joints (e.g. both hands and feet) Vould you like to add any comments about your responses above?	Deep vein thrombosis, single lower limb, not including calf veins Deep vein thrombosis, single lower limb, not including calf veins Festes Thyroid Carotid Doppler Musculo-skeletal: 1 area (e.g. right shoulder) Musculo-skeletal: 2 areas (e.g. both shoulders) Musculo-skeletal: multiple joints (e.g. both hands and feet) Would you like to add any comments about your responses above?	Deep vein thrombosis, single lower limb, including calf veins Deep vein thrombosis, single lower limb, not including calf veins Testes Thyroid Carotid Doppler Musculo-skeletal: 1 area (e.g. right shoulder) Musculo-skeletal: 2 areas (e.g. both shoulders) Musculo-skeletal: multiple joints (e.g. both hands and feet) Vould you like to add any comments about your responses above?	eep vein thrombosis, single lower limb, including calf veins eep vein thrombosis, single lower limb, not including calf veins estes hyroid arotid Doppler lusculo-skeletal: 1 area (e.g. right shoulder) lusculo-skeletal: 2 areas (e.g. both shoulders) lusculo-skeletal: multiple joints (e.g. both hands and feet) // Ould you like to add any comments about your responses above?	eep vein thrombosis, single lower limb, including calf veins eep vein thrombosis, single lower limb, not including calf veins estes estes estes enviroid errotid Doppler exculo-skeletal: 1 area (e.g. right shoulder) exculo-skeletal: 2 areas (e.g. both shoulders) exculo-skeletal: multiple joints (e.g. both hands and feet) Fould you like to add any comments about your responses above?	emale pelvic ultrasound examination including endovaginal scan	_	V
Deep vein thrombosis, single lower limb, not including calf veins Testes Thyroid Carotid Doppler Musculo-skeletal: 1 area (e.g. right shoulder) Musculo-skeletal: 2 areas (e.g. both shoulders) Musculo-skeletal: multiple joints (e.g. both hands and feet) Would you like to add any comments about your responses above?	Deep vein thrombosis, single lower limb, not including calf veins Testes Thyroid Carotid Doppler Musculo-skeletal: 1 area (e.g. right shoulder) Musculo-skeletal: 2 areas (e.g. both shoulders) Musculo-skeletal: multiple joints (e.g. both hands and feet) Would you like to add any comments about your responses above?	Deep vein thrombosis, single lower limb, not including calf veins Testes Thyroid Carotid Doppler Musculo-skeletal: 1 area (e.g. right shoulder) Musculo-skeletal: 2 areas (e.g. both shoulders) Musculo-skeletal: multiple joints (e.g. both hands and feet) Would you like to add any comments about your responses above?	eep vein thrombosis, single lower limb, not including calf veins estes hyroid arotid Doppler lusculo-skeletal: 1 area (e.g. right shoulder) lusculo-skeletal: 2 areas (e.g. both shoulders) lusculo-skeletal: multiple joints (e.g. both hands and feet) // Ould you like to add any comments about your responses above?	eep vein thrombosis, single lower limb, not including calf veins estes hyroid arotid Doppler usculo-skeletal: 1 area (e.g. right shoulder) usculo-skeletal: 2 areas (e.g. both shoulders) usculo-skeletal: multiple joints (e.g. both hands and feet) dould you like to add any comments about your responses above?	pper abdomen and pelvis (female) including endovaginal scan	~	V
Testes Thyroid Carotid Doppler Musculo-skeletal: 1 area (e.g. right shoulder) Musculo-skeletal: 2 areas (e.g. both shoulders) Musculo-skeletal: multiple joints (e.g. both hands and feet) Vould you like to add any comments about your responses above?	Thyroid Carotid Doppler Musculo-skeletal: 1 area (e.g. right shoulder) Musculo-skeletal: 2 areas (e.g. both shoulders) Musculo-skeletal: multiple joints (e.g. both hands and feet) Vould you like to add any comments about your responses above?	Testes Thyroid Carotid Doppler Musculo-skeletal: 1 area (e.g. right shoulder) Musculo-skeletal: 2 areas (e.g. both shoulders) Musculo-skeletal: multiple joints (e.g. both hands and feet) Vould you like to add any comments about your responses above?	estes hyroid arotid Doppler lusculo-skeletal: 1 area (e.g. right shoulder) lusculo-skeletal: 2 areas (e.g. both shoulders) lusculo-skeletal: multiple joints (e.g. both hands and feet) // Ould you like to add any comments about your responses above?	arctid Doppler usculo-skeletal: 1 area (e.g. right shoulder) usculo-skeletal: 2 areas (e.g. both shoulders) usculo-skeletal: multiple joints (e.g. both hands and feet) vould you like to add any comments about your responses above?	eep vein thrombosis, single lower limb, including calf veins		V
Thyroid Carotid Doppler Musculo-skeletal: 1 area (e.g. right shoulder) Musculo-skeletal: 2 areas (e.g. both shoulders) Musculo-skeletal: multiple joints (e.g. both hands and feet) Would you like to add any comments about your responses above?	Thyroid Carotid Doppler Musculo-skeletal: 1 area (e.g. right shoulder) Musculo-skeletal: 2 areas (e.g. both shoulders) Musculo-skeletal: multiple joints (e.g. both hands and feet) Would you like to add any comments about your responses above?	Thyroid Carotid Doppler Musculo-skeletal: 1 area (e.g. right shoulder) Musculo-skeletal: 2 areas (e.g. both shoulders) Musculo-skeletal: multiple joints (e.g. both hands and feet) Would you like to add any comments about your responses above?	hyroid arotid Doppler Jusculo-skeletal: 1 area (e.g. right shoulder) Jusculo-skeletal: 2 areas (e.g. both shoulders) Jusculo-skeletal: multiple joints (e.g. both hands and feet) Jould you like to add any comments about your responses above?	hyroid arotid Doppler usculo-skeletal: 1 area (e.g. right shoulder) usculo-skeletal: 2 areas (e.g. both shoulders) usculo-skeletal: multiple joints (e.g. both hands and feet) y y y y y y y y y y y y y	eep vein thrombosis, single lower limb, not including calf veins	-	_
Carotid Doppler Musculo-skeletal: 1 area (e.g. right shoulder) Musculo-skeletal: 2 areas (e.g. both shoulders) Musculo-skeletal: multiple joints (e.g. both hands and feet) Vould you like to add any comments about your responses above?	Carotid Doppler Musculo-skeletal: 1 area (e.g. right shoulder) Musculo-skeletal: 2 areas (e.g. both shoulders) Musculo-skeletal: multiple joints (e.g. both hands and feet) Vould you like to add any comments about your responses above?	Carotid Doppler Musculo-skeletal: 1 area (e.g. right shoulder) Musculo-skeletal: 2 areas (e.g. both shoulders) Musculo-skeletal: multiple joints (e.g. both hands and feet) Vould you like to add any comments about your responses above?	arotid Doppler Jusculo-skeletal: 1 area (e.g. right shoulder) Jusculo-skeletal: 2 areas (e.g. both shoulders) Jusculo-skeletal: multiple joints (e.g. both hands and feet) Jould you like to add any comments about your responses above?	arotid Doppler usculo-skeletal: 1 area (e.g. right shoulder) usculo-skeletal: 2 areas (e.g. both shoulders) usculo-skeletal: multiple joints (e.g. both hands and feet) // Ould you like to add any comments about your responses above?	estes	▼	•
Musculo-skeletal: 1 area (e.g. right shoulder) Musculo-skeletal: 2 areas (e.g. both shoulders) Musculo-skeletal: multiple joints (e.g. both hands and feet) Would you like to add any comments about your responses above?	Musculo-skeletal: 1 area (e.g. right shoulder) Musculo-skeletal: 2 areas (e.g. both shoulders) Musculo-skeletal: multiple joints (e.g. both hands and feet) Would you like to add any comments about your responses above?	Musculo-skeletal: 1 area (e.g. right shoulder) Musculo-skeletal: 2 areas (e.g. both shoulders) Musculo-skeletal: multiple joints (e.g. both hands and feet) Would you like to add any comments about your responses above?	lusculo-skeletal: 1 area (e.g. right shoulder) lusculo-skeletal: 2 areas (e.g. both shoulders) lusculo-skeletal: multiple joints (e.g. both hands and feet) // Ould you like to add any comments about your responses above?	usculo-skeletal: 1 area (e.g. right shoulder) usculo-skeletal: 2 areas (e.g. both shoulders) usculo-skeletal: multiple joints (e.g. both hands and feet) ould you like to add any comments about your responses above?	hyroid	V	•
Musculo-skeletal: 2 areas (e.g. both shoulders) Musculo-skeletal: multiple joints (e.g. both hands and feet) Vould you like to add any comments about your responses above?	Musculo-skeletal: 2 areas (e.g. both shoulders) Musculo-skeletal: multiple joints (e.g. both hands and feet) Would you like to add any comments about your responses above?	Musculo-skeletal: 2 areas (e.g. both shoulders) Musculo-skeletal: multiple joints (e.g. both hands and feet) Vould you like to add any comments about your responses above?	dusculo-skeletal: 2 areas (e.g. both shoulders) dusculo-skeletal: multiple joints (e.g. both hands and feet) dould you like to add any comments about your responses above?	usculo-skeletal: 2 areas (e.g. both shoulders) usculo-skeletal: multiple joints (e.g. both hands and feet) ould you like to add any comments about your responses above?	arotid Doppler	V	•
Would you like to add any comments about your responses above?	Would you like to add any comments about your responses above?	Would you like to add any comments about your responses above?	Jould you like to add any comments about your responses above?	ould you like to add any comments about your responses above?	lusculo-skeletal: 1 area (e.g. right shoulder)	•	•
Vould you like to add any comments about your responses above?	Vould you like to add any comments about your responses above?	Vould you like to add any comments about your responses above?	ould you like to add any comments about your responses above?	ould you like to add any comments about your responses above?	lusculo-skeletal: 2 areas (e.g. both shoulders)	•	•
					lusculo-skeletal: multiple joints (e.g. both hands and feet)	•	•
					ould you like to add any comments about your respo	onses above?	
eaching time per case	eaching time per case	eaching time per case	eaching time per case	aching time per case			
					eaching time per case		

Ultrasound examination times survey
Do you allow any extra time for teaching per case?
C No extra time
C 5 minutes extra
O 10 minutes extra
C 15 minutes extra
C 20 minutes or more extra
Would you like to add any comments about your response above?
Changes
In the last two years have examination times changed in your department?
C Yes - examination times have increased on average
C Yes - examination times have decreased on average
O No - examination times have not changed
If examination times have changed, please give the reason below. (Select all that apply.)
☐ Change in procedures
Pressure to increase number of patients seen
□ Not known
□ Not applicable
Other (please specify)
Would you like to add any comments about your responses above?
Type of employer
Are you the lead sonographer/departmental manager?
O Yes
○ No

Ultrasound examination times survey
Please give the country of the UK you are working in:
© England
O Northern Ireland
C Scotland
C Wales
Who is your main employer?
O NHS
C Independent or private healthcare company
Other (please specify)
Independent / Private
Which of the following best describes the examinations you carry out?
C I undertake NHS ultrasound examinations
C I undertake both NHS referrals and private examinations
O I only undertake private ultrasound examinations
Other (please specify)
Difference between NHS and private examinations
Is there any difference in the time allowed for NHS referrals compared to private examinations? Please describe.
Your general comments
Have you any comments about ultrasound examination times either as they apply to your unit or in general terms?